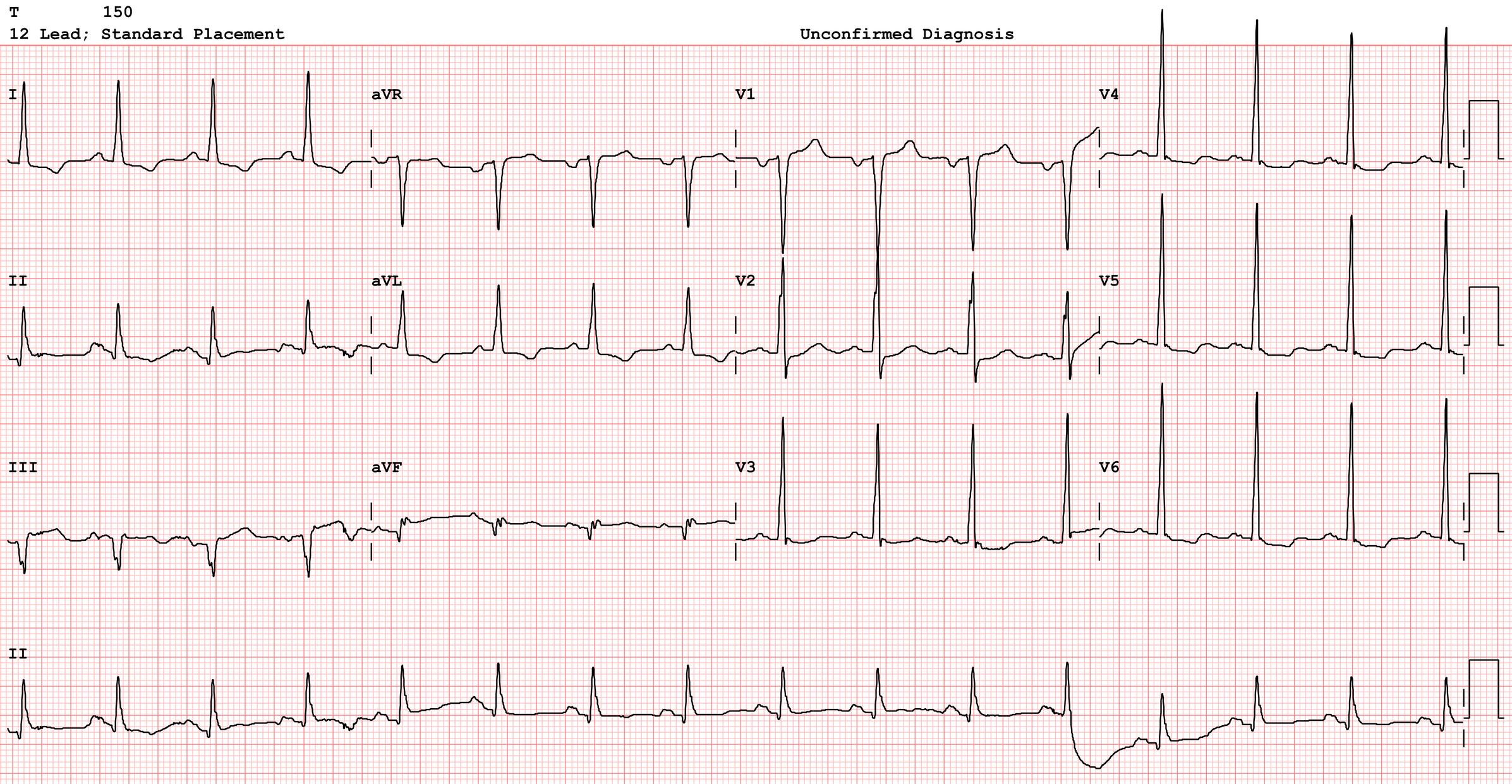
MERUGU LAXMAIAH 03/08/2021 16:42:12

70 Years Male SRINIVASA HEART CENTRE,HNK,WGL.

Rate	92	. SINUS RHYTHM	normal P axis, V-rate 50- 99
RR	652	. LEFT ATRIAL ENLARGEMENT	P, P'>60mS, <-0.15mV V1
PR	155	. ABNORMAL R-WAVE PROGRESSION, EARLY TRANSITION	QRS area>0 in V2
QRSD	91	. PROBABLE LVH WITH SECONDARY REPOL ABNRM	multiple LVH criteria
QT	351	. ABNORMAL INFERIOR Q WAVES	Qs add to 80 mS in II III aVF
QTcB	435	. MINIMAL ST ELEVATION, INFERIOR LEADS	ST >0.06mV, II III aVF
QTcF	405		
--AXIS--			
P	24		
QRS	1		
T	150		

- ABNORMAL ECG -

12 Lead; Standard Placement Unconfirmed Diagnosis



Device: Speed: 25 mm/sec Limb: 10 mm/mV Chest: 10.0 mm/mV F 60~ 0.15-150 Hz 100B CL P?